

FOUET-0296660

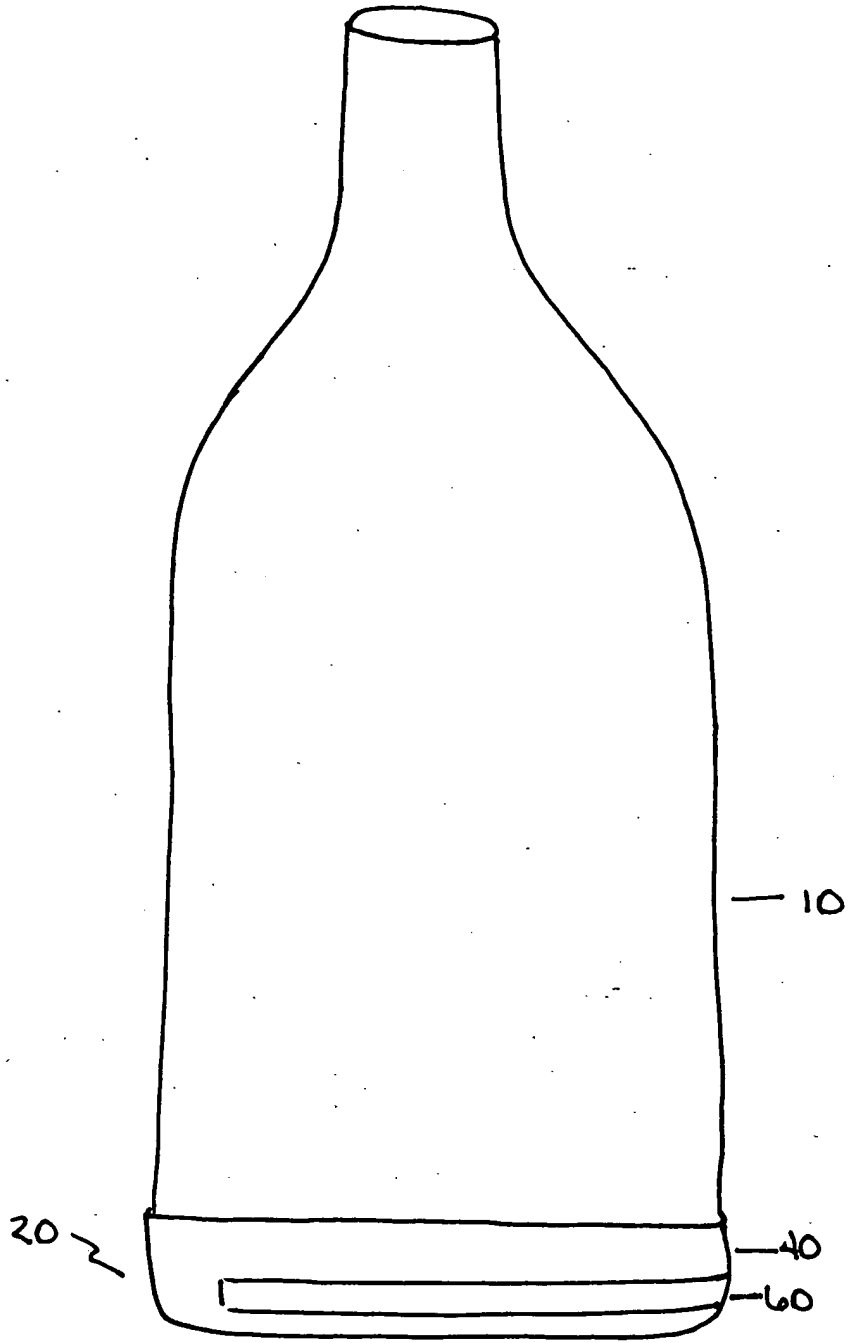

Figure 1

Figure 2

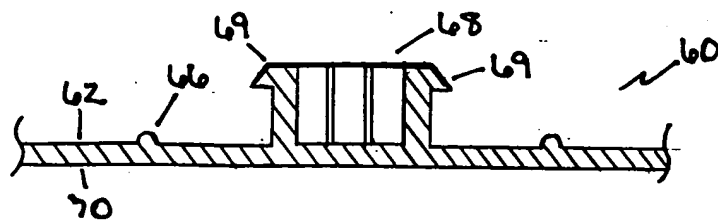

Figure 3



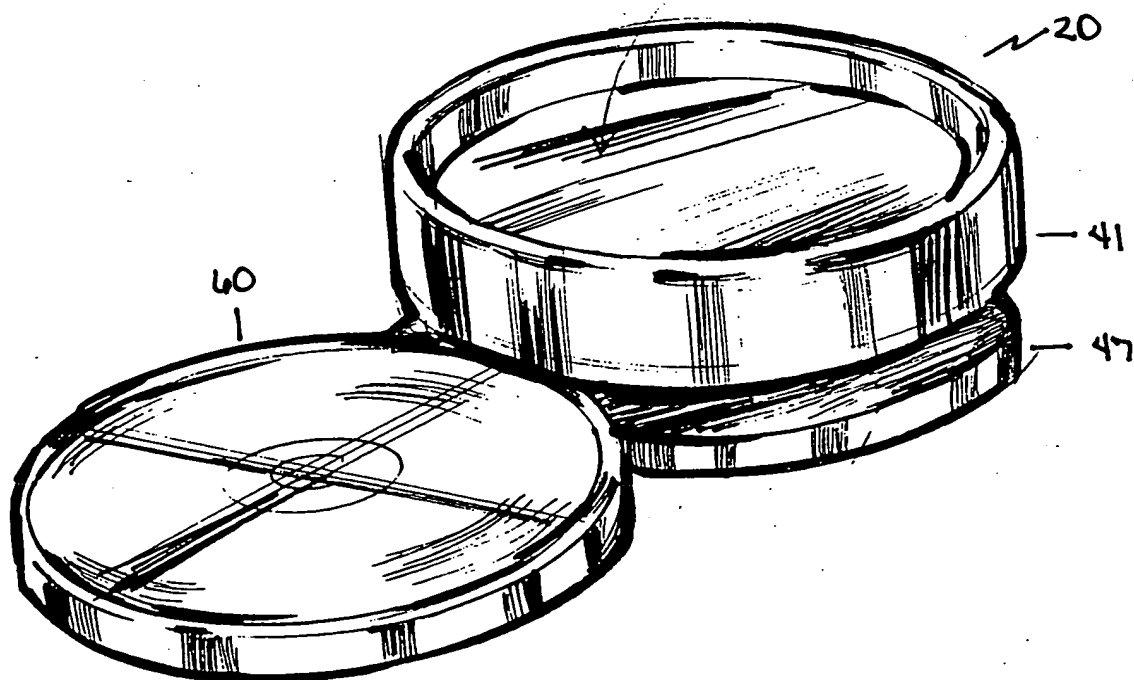

000000-112001

Figure 4

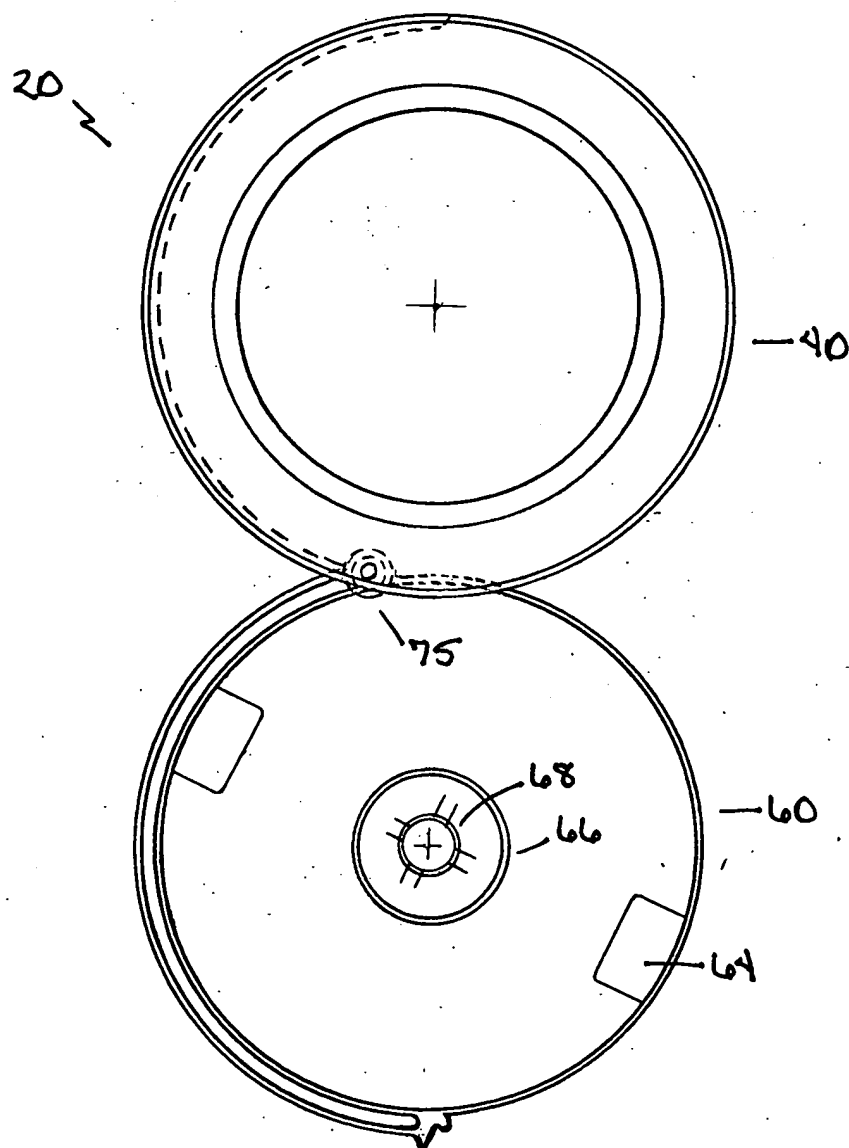

FIG. 5

Figure 5

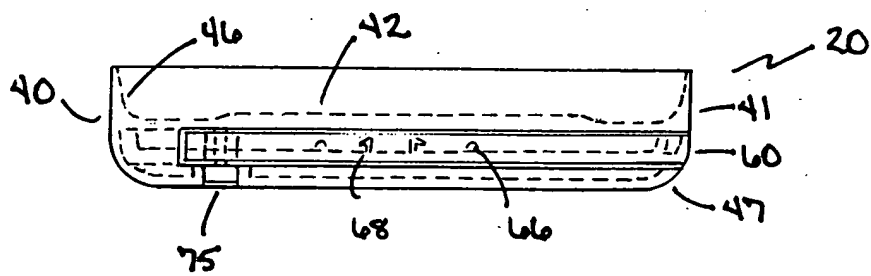

Figure 6

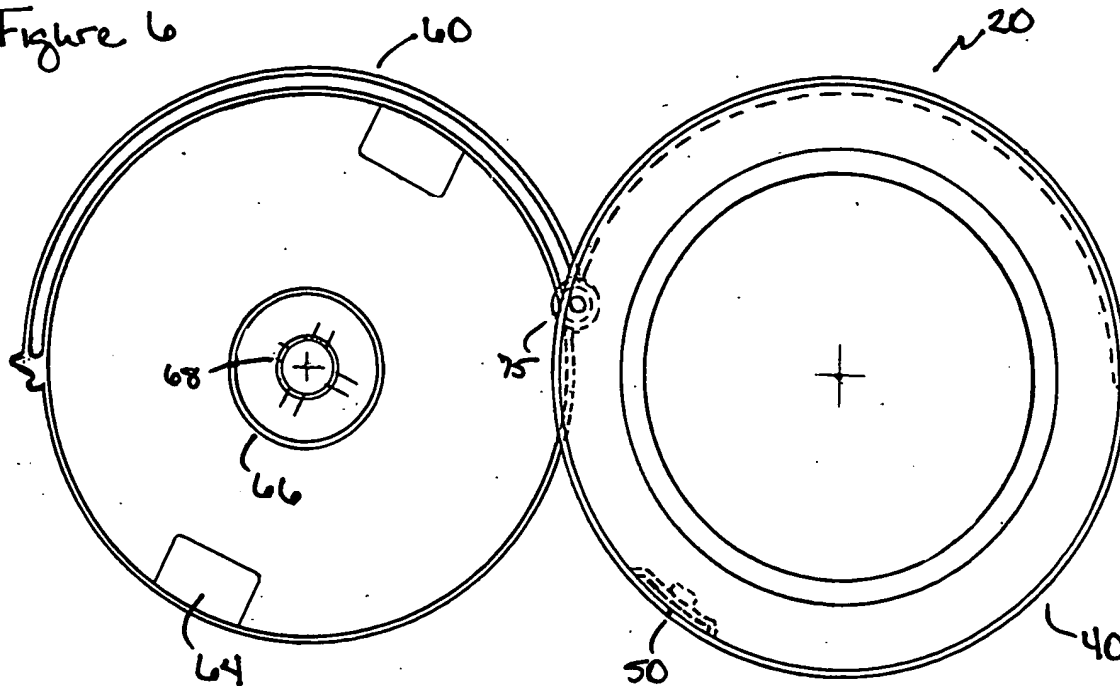

Figure 7

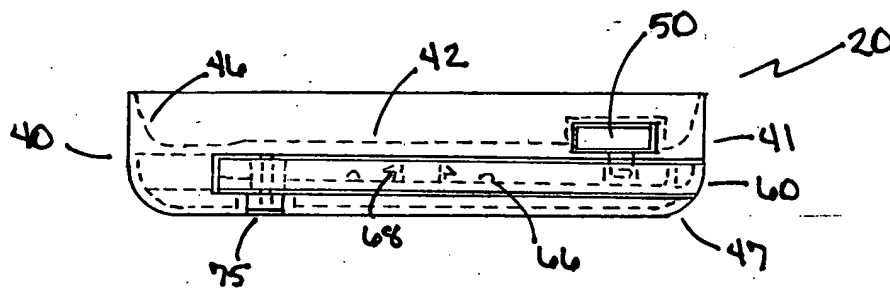

Figure 8

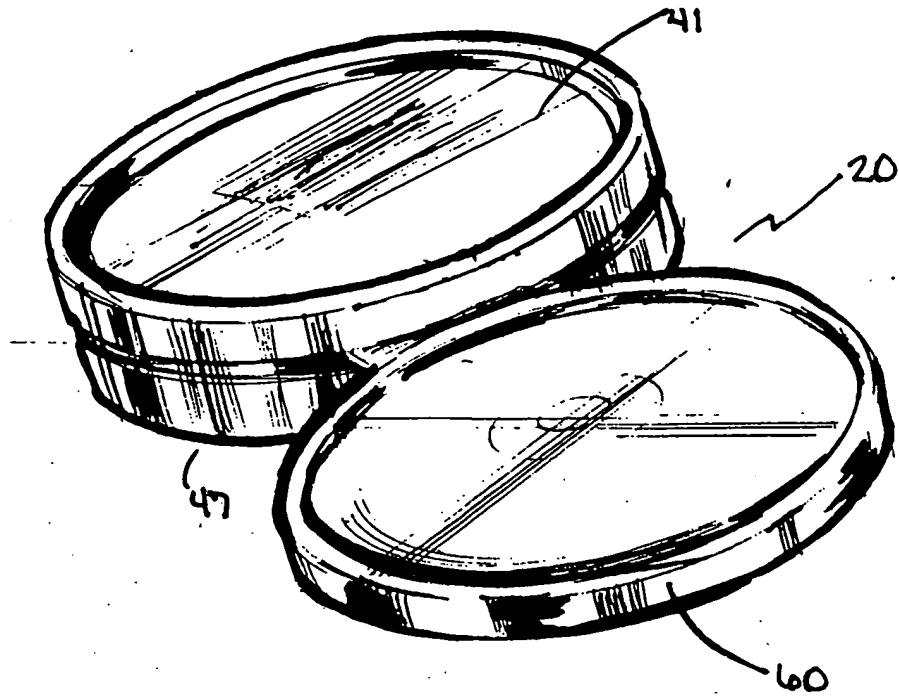

Figure 9

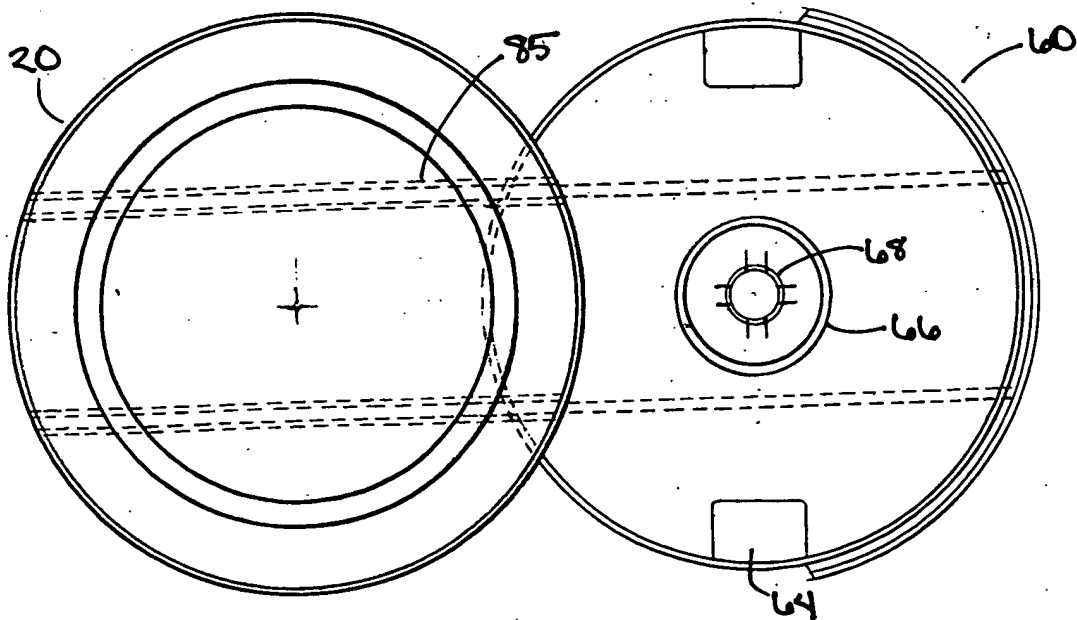

FIG. 9

Figure 10

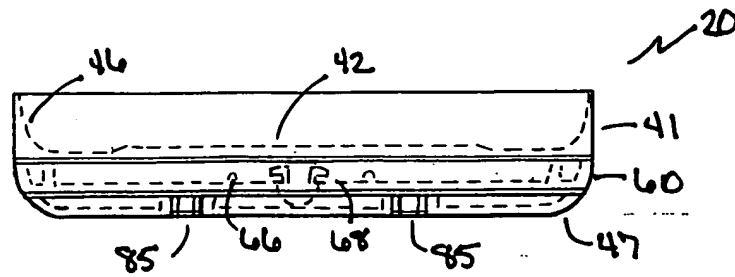

Figure 11

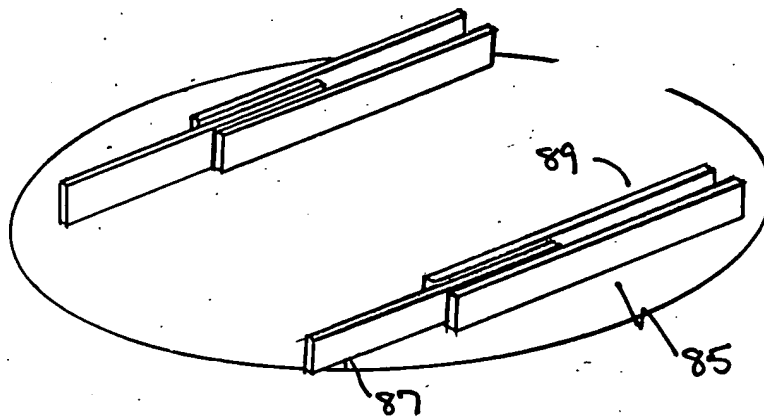

Figure 12



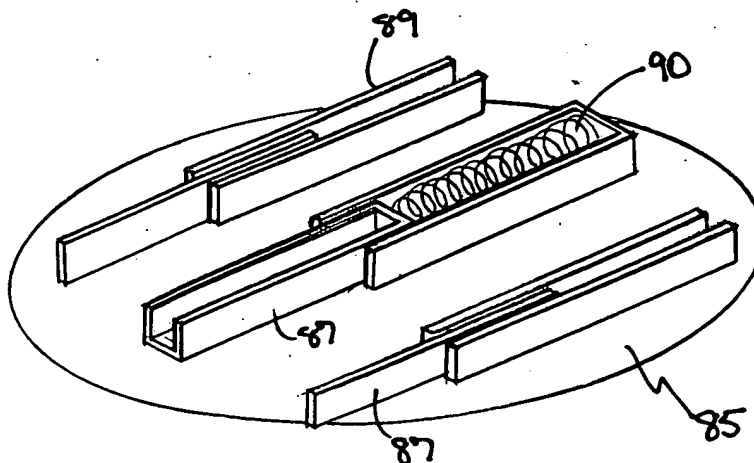

FOUETT-0696660

Figure 13

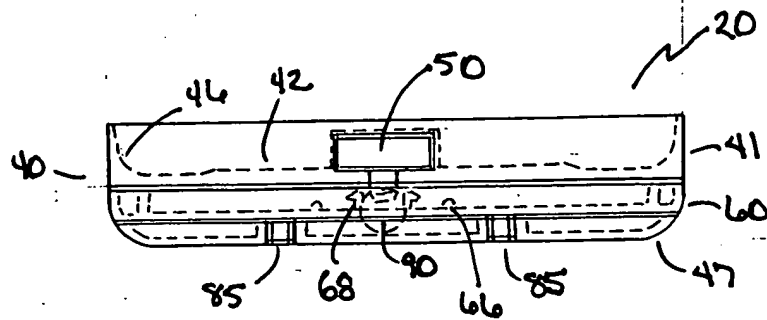

Figure 14

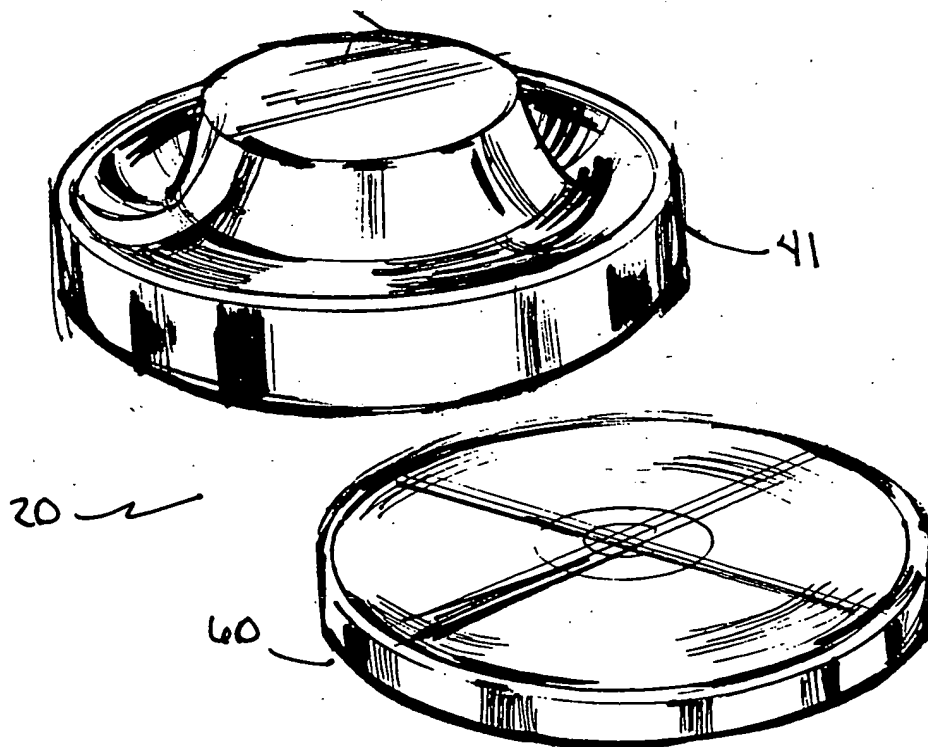

FIGURE 13

Figure 15

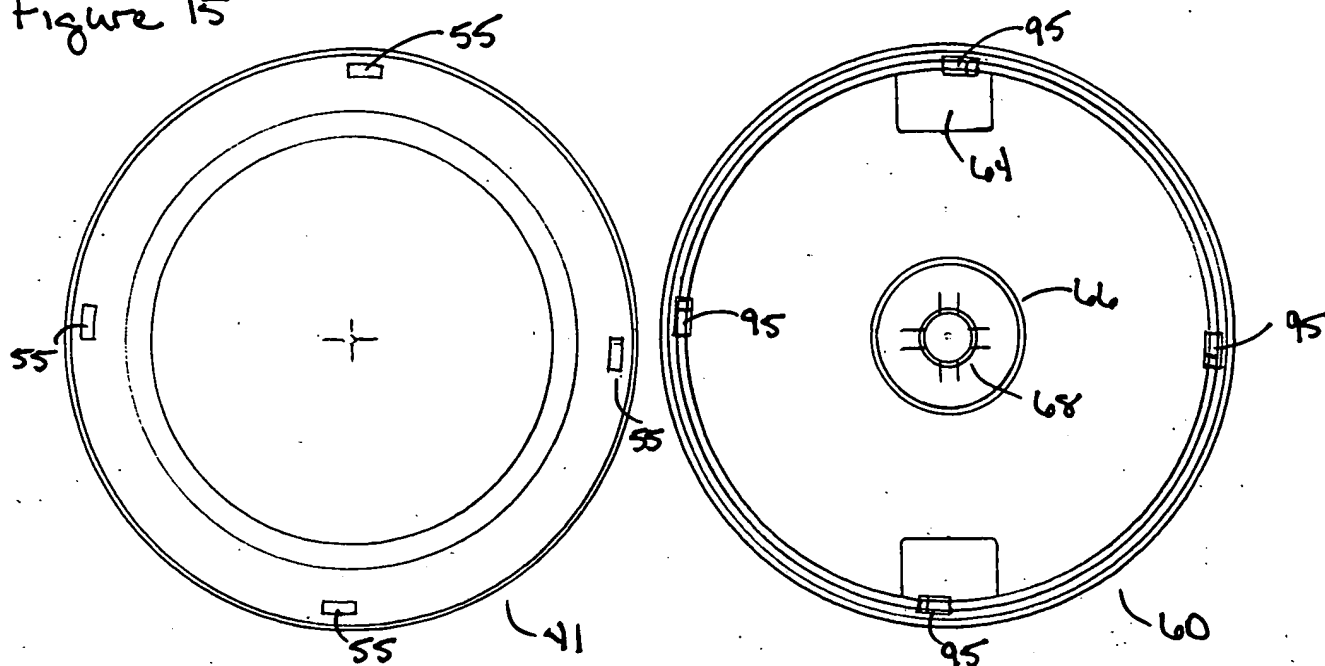

Figure 16

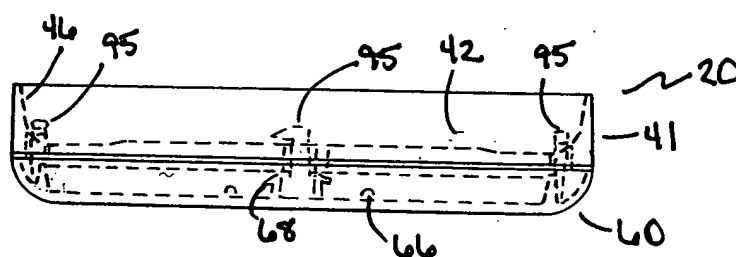

Figure 17

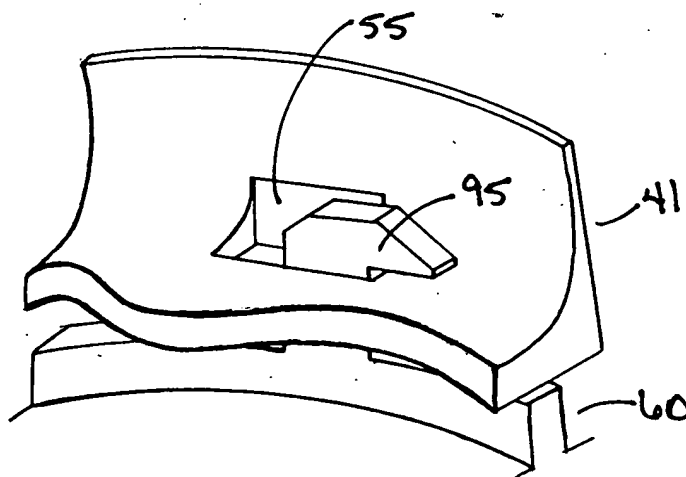

Figure 18

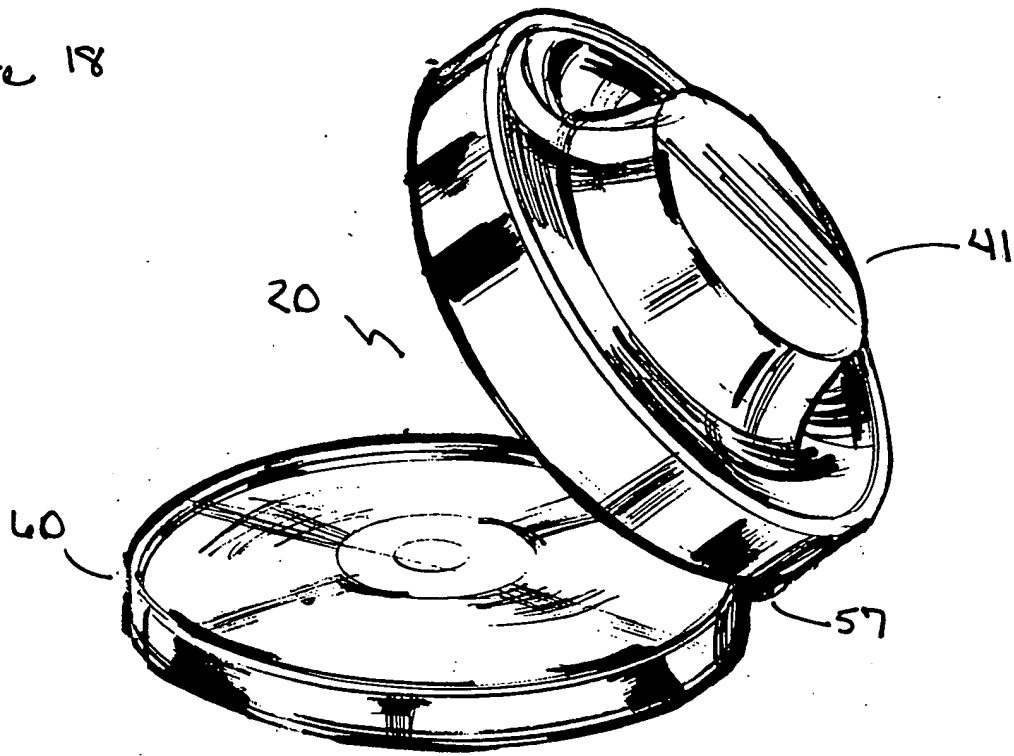

Figure 19



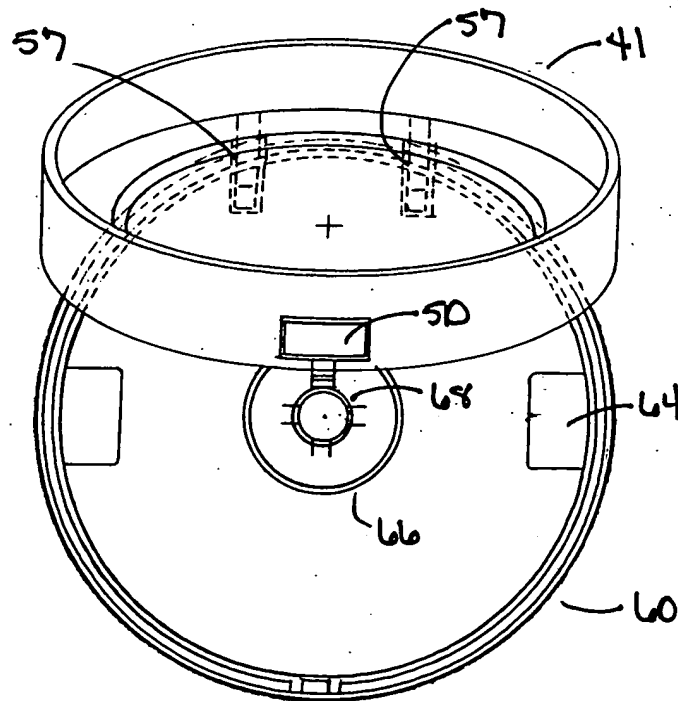

FOOT-02900000

Case	Age	Sex	Occupation	Duration of illness	Site of lesion	Pathological changes	Microscopic findings	Diagnosis
1	25	M	Teacher	10 years	Left eye	Choroid	Small, dark, pigmented, subretinal lesion	Choroidal melanoma
2	35	F	Housewife	5 years	Right eye	Retina	Large, pale, subretinal lesion	Retinal melanoma
3	45	M	Farmer	15 years	Left eye	Choroid	Small, dark, pigmented, subretinal lesion	Choroidal melanoma
4	55	F	Teacher	10 years	Right eye	Retina	Large, pale, subretinal lesion	Retinal melanoma
5	65	M	Farmer	20 years	Left eye	Choroid	Small, dark, pigmented, subretinal lesion	Choroidal melanoma
6	75	F	Housewife	15 years	Right eye	Retina	Large, pale, subretinal lesion	Retinal melanoma
7	85	M	Farmer	25 years	Left eye	Choroid	Small, dark, pigmented, subretinal lesion	Choroidal melanoma
8	95	F	Housewife	30 years	Right eye	Retina	Large, pale, subretinal lesion	Retinal melanoma

